## Endoscopic removal of frontal sinus osteoma

#### **Preoperative CT**

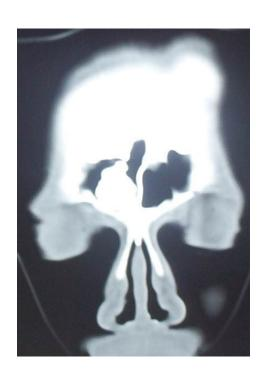

#### **Postoperative CT, endoscopy**

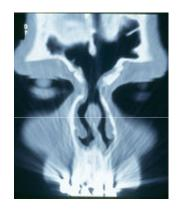

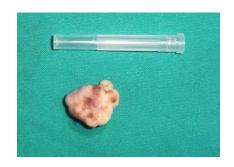

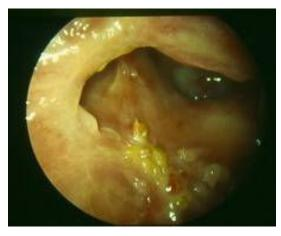

### Endoscopic removal of juvenile angiofibroma

#### **Preoperative MRI**

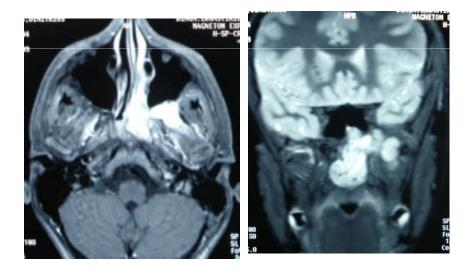

### **Postoperative MRI**

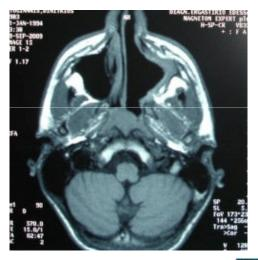

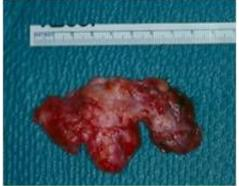

# Video endoscopic removal angiofibroma

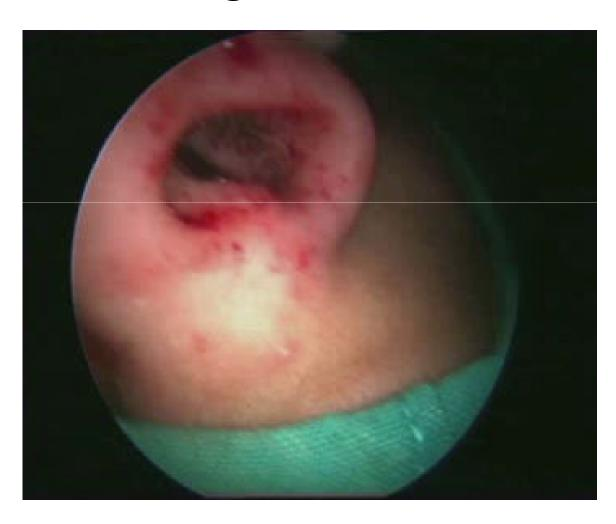

## Adenocarcinoma – medial maxillectomy

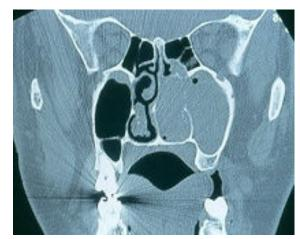

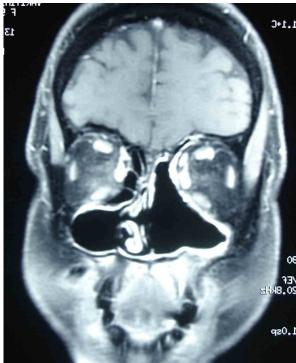

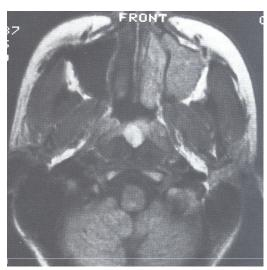

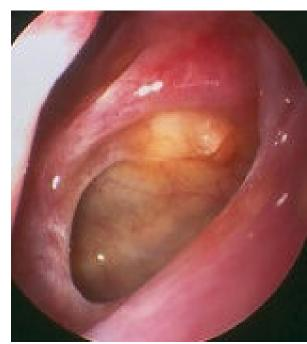

# Olfactory neuroblastoma

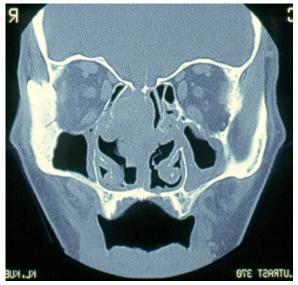

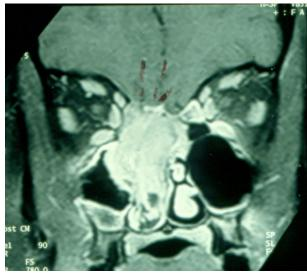

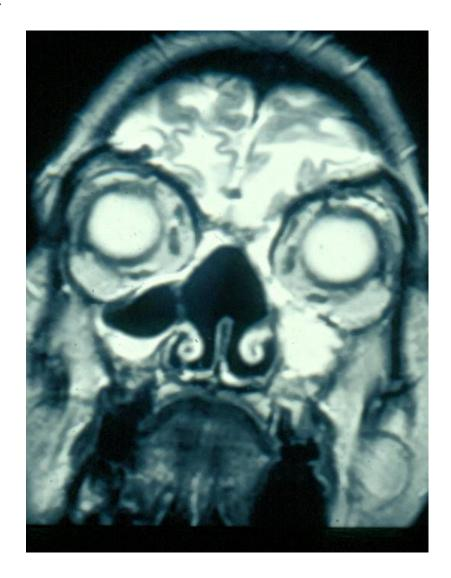

## Traumatic skull base defect

Patient, CT preoperative Video





